2/11



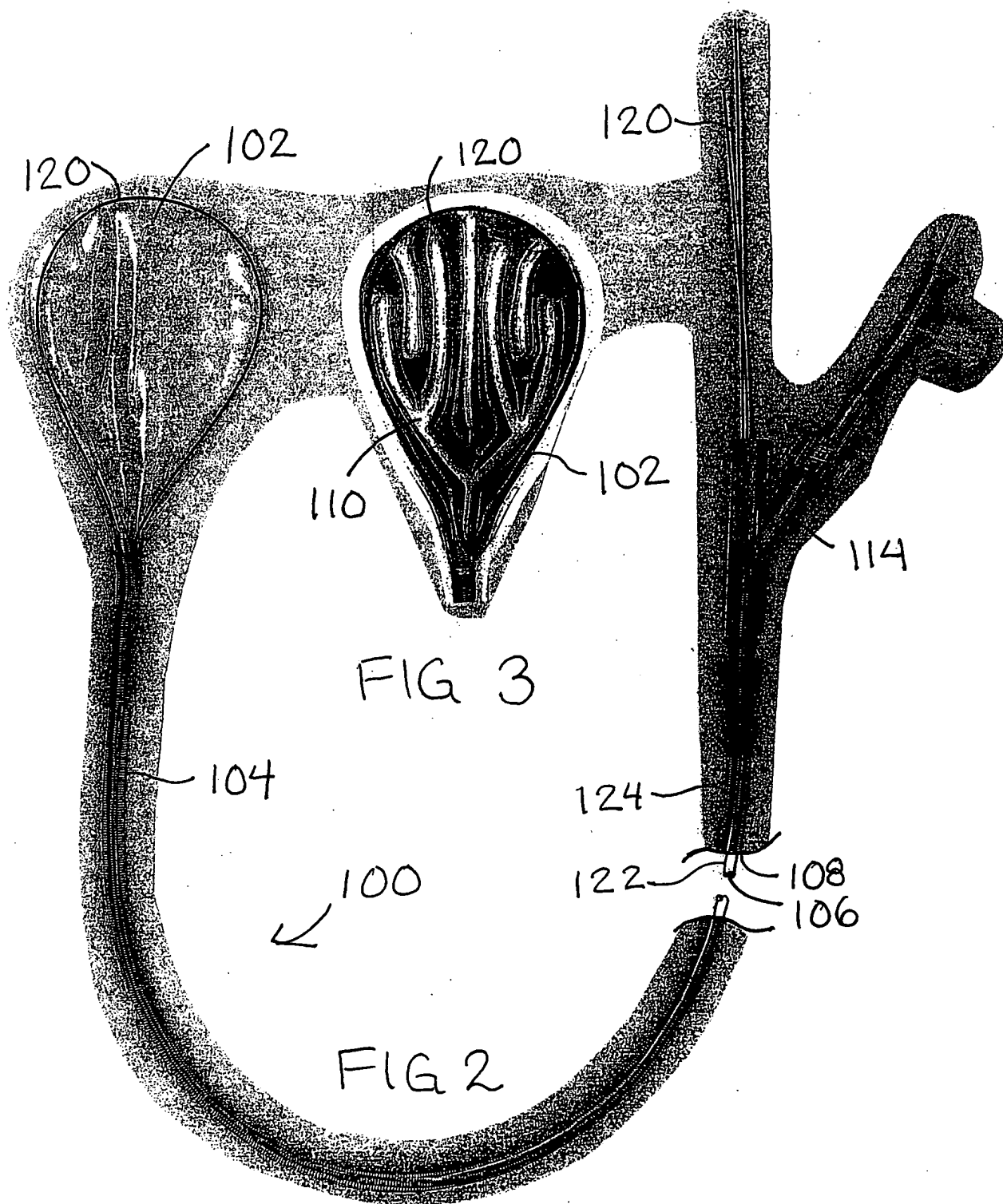

3/11

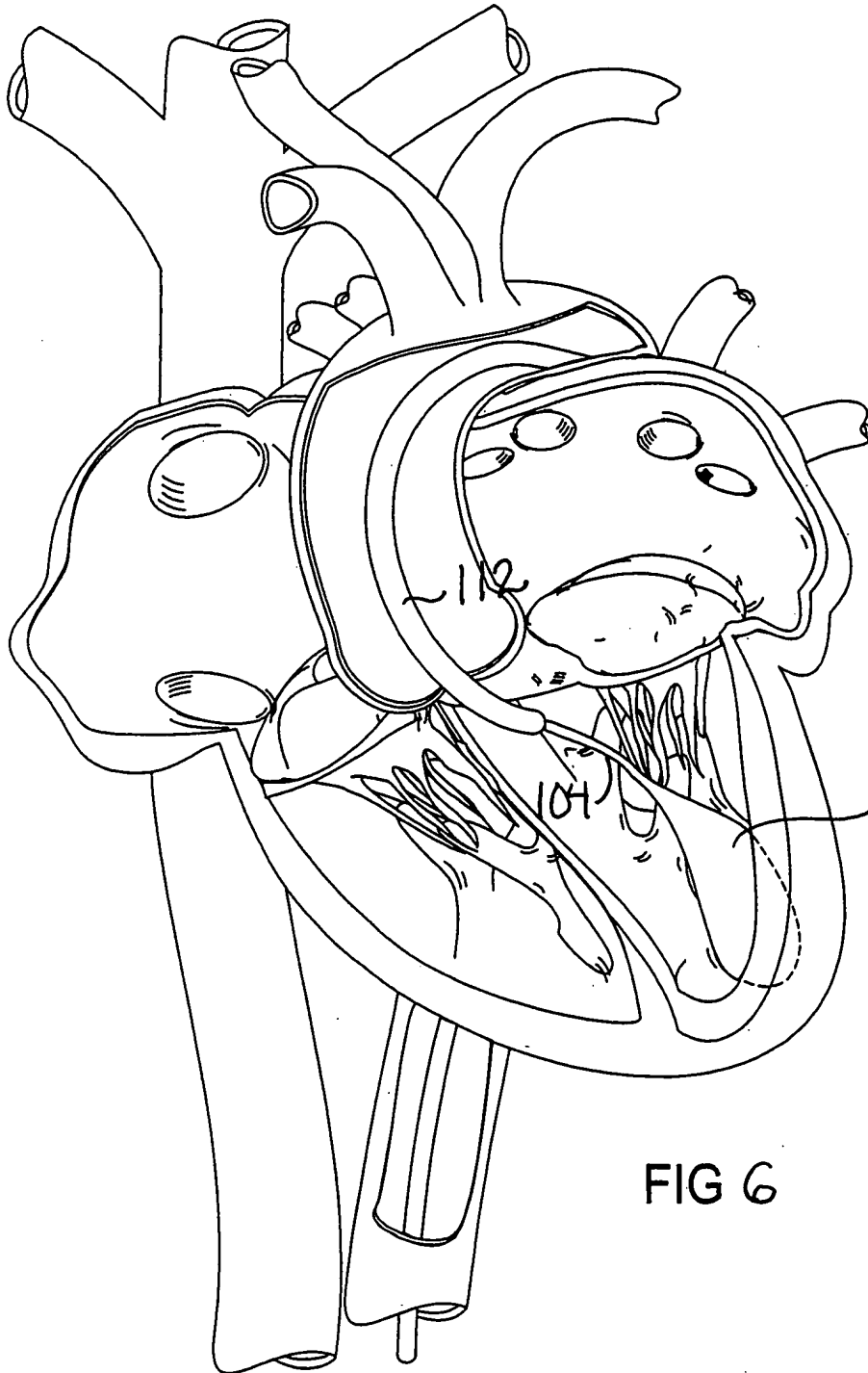

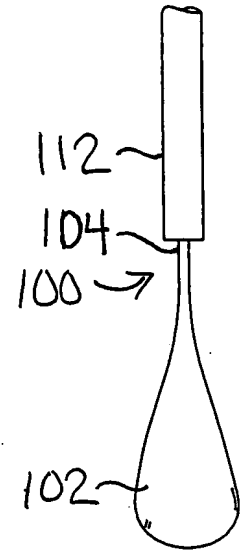

FIG 4

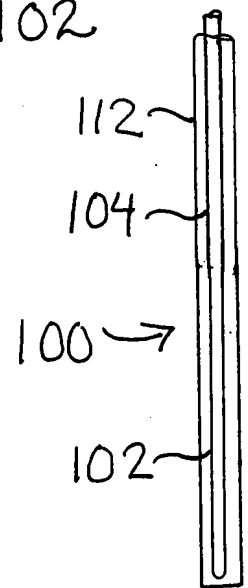

FIG 5

4/11



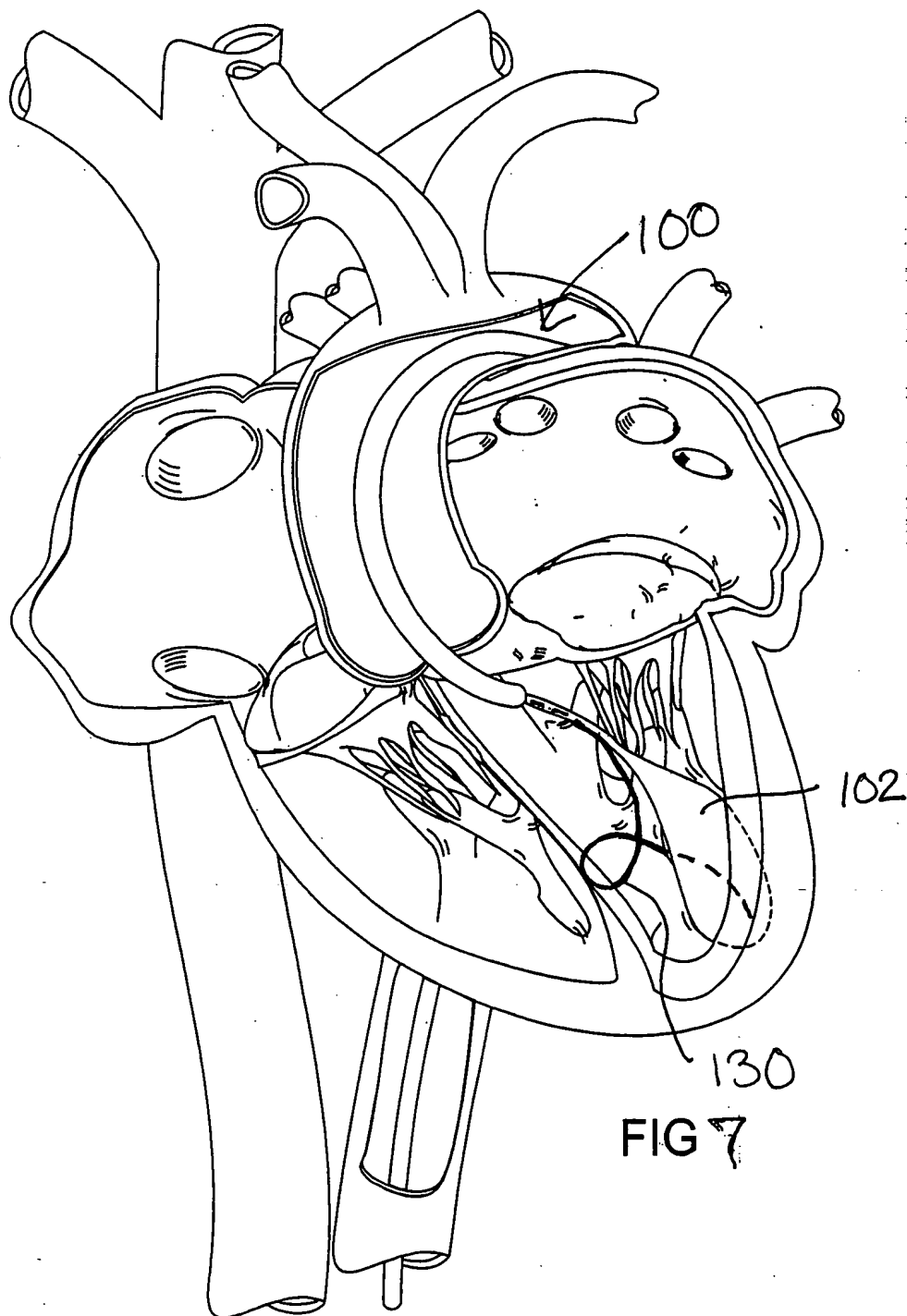

5/11

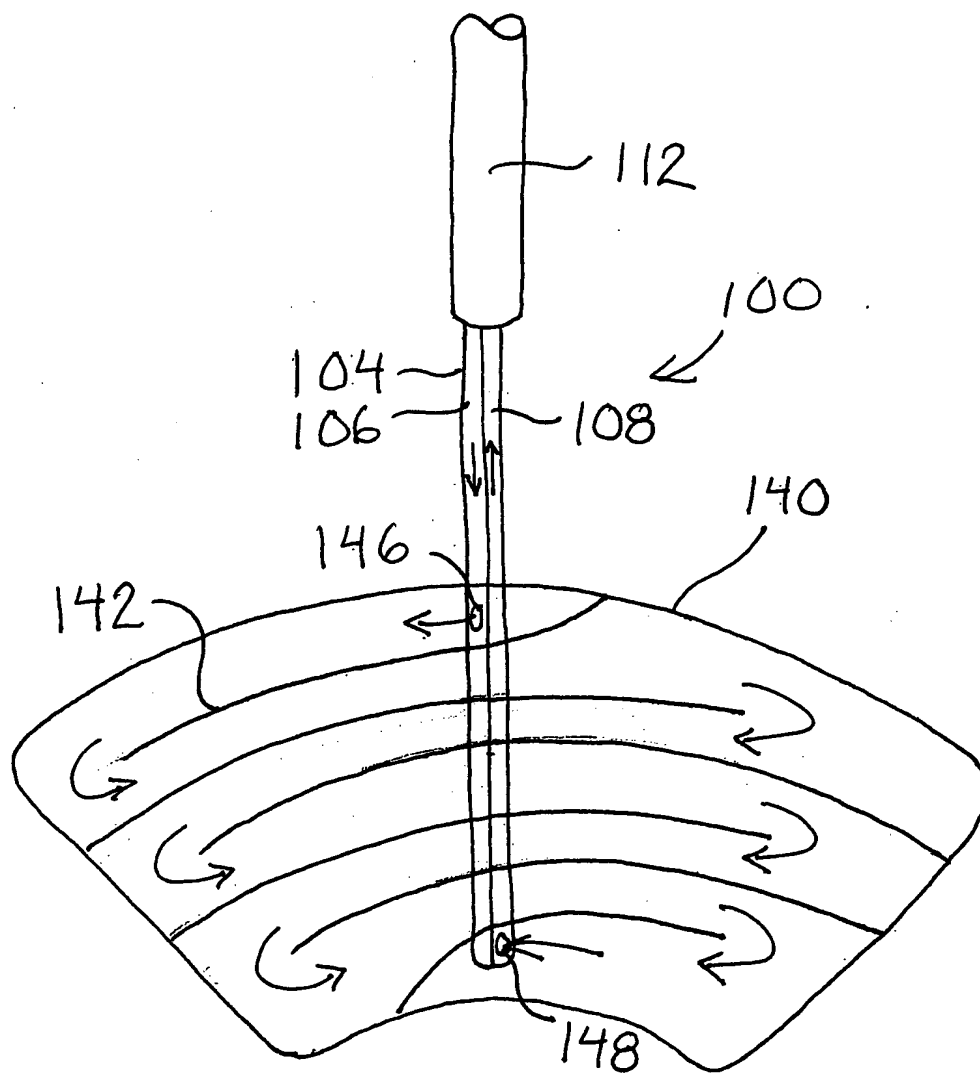

FIG 8

Left common carotid artery

Left subclavian artery

Ligamentum
arteriosum

To the
lungs

From
the lungs

Fossa
ovalis

Coronary
sinusValve
cusp

Valve
cusps

144

✓ 100

140

Trabeculae
carneae

Myocardium
Interventricular septum

ANTERIOR VIEW OF HEART CAVITIES

FIG 9

7/11



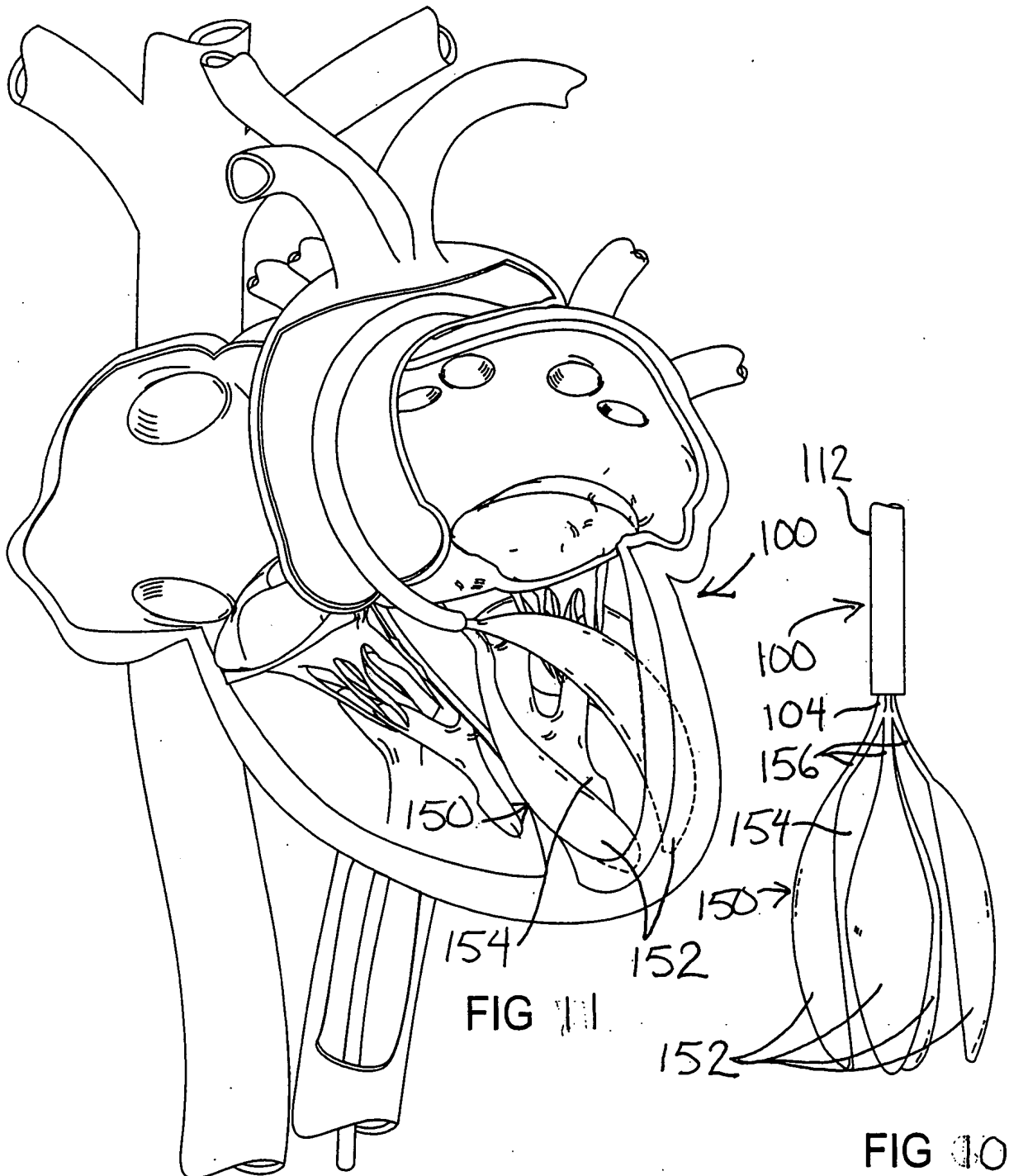

8/11

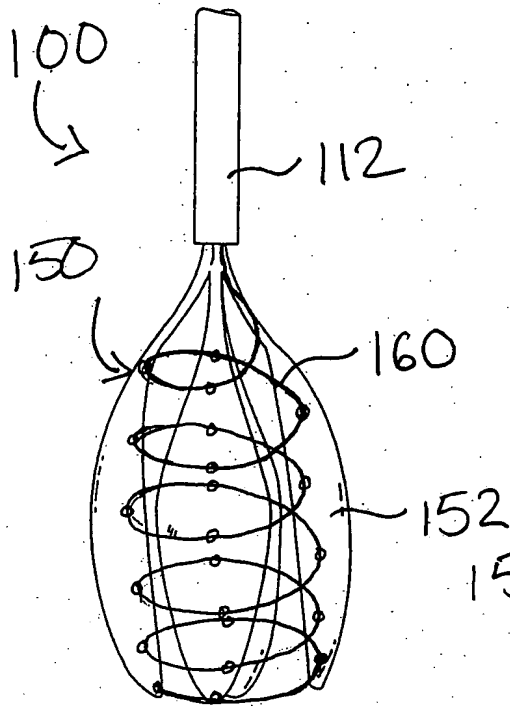

FIG 12

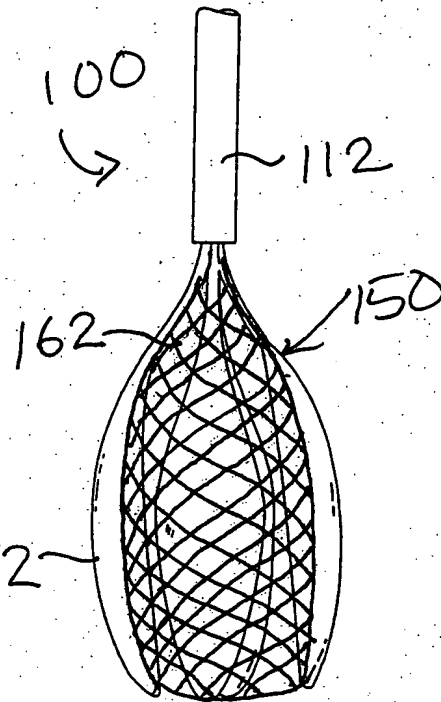

FIG 13

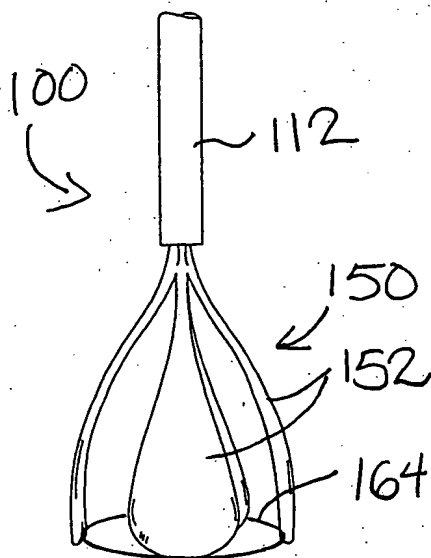

FIG 14

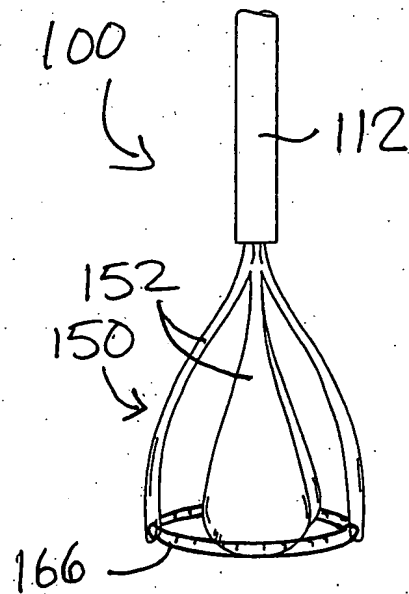

FIG 15

9/11

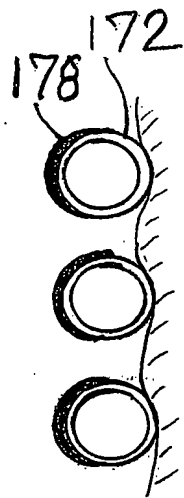

FIG 18

FIG 17

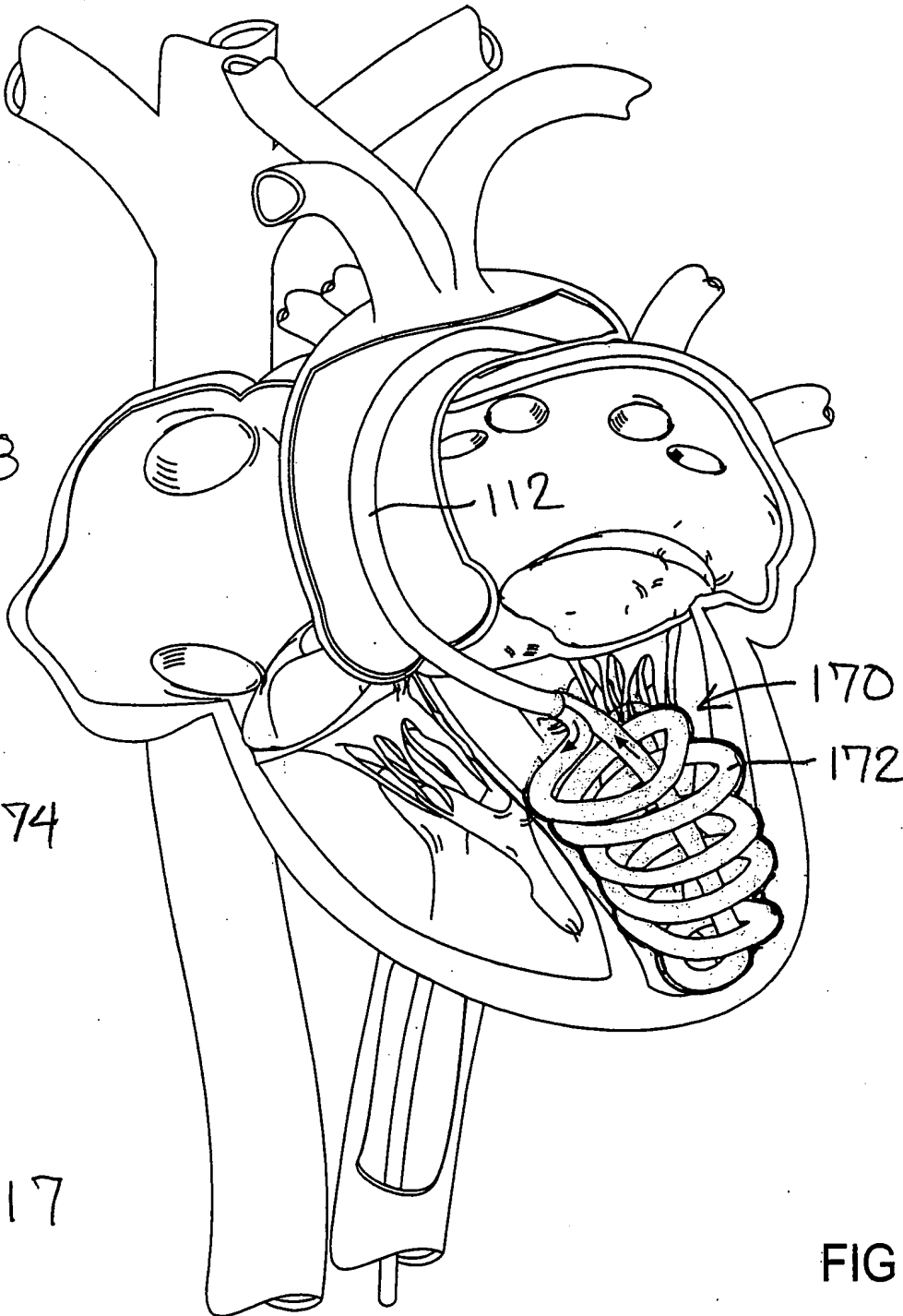

FIG 16

10/11

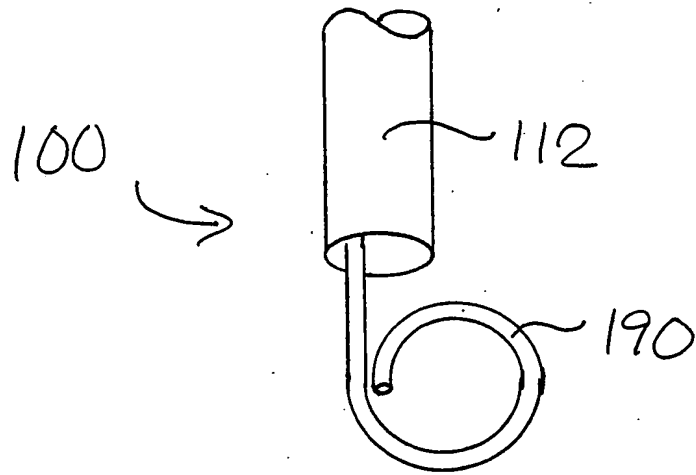

FIG 19

FIG 20

11/11

FIG 22

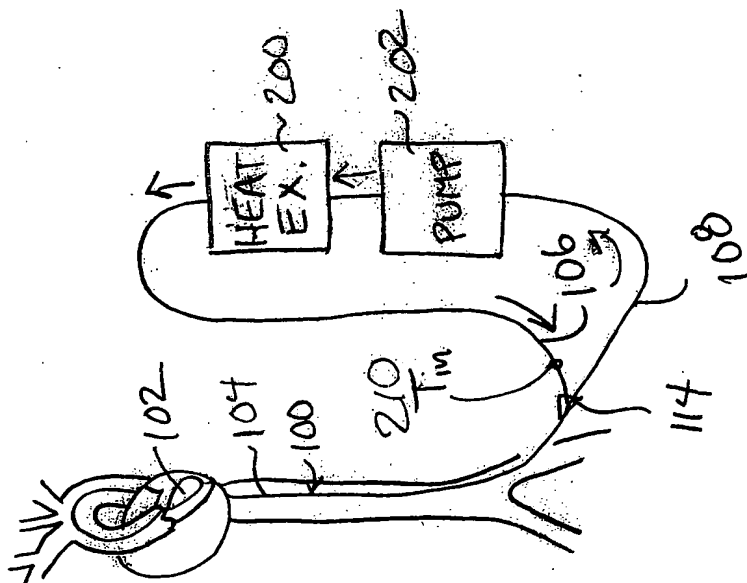

FIG 21

